PERCUTANEOUS LUMBAR DISC DECOMPRESSION

Vijay Singh, MD, and Richard Derby, MD

Chronic low back pain is a major social, economic, and healthcare issue in the United States. Various techniques are utilized in managing discogenic pain, with or without disc herniation. Percutaneous techniques are rapidly replacing traditional open surgery in operations requiring discectomy, decompression, and fusion. The percutaneous access to the disc was first used in the 1950s to biopsy the disc with needles. Percutaneous access to the disc using endoscopic techniques was developed in the 1970s.

Technical advances in the use of intradiscal therapies led to the development of intradiscal electrothermal annuloplasty (IDET®), DISC Nucleoplasty™, and

Among chronic pain disorders, pain arising from various structures of the spine constitutes the majority of problems (1). The lifetime prevalence of low back pain has been reported as high as 80% (1-6). Studies of the prevalence of low back pain and impact on the general health showed 25% of patients reporting Grade II to IV low back pain (high pain intensity with disability) (4). The studies evaluating chronic low back pain estimated the average age-related prevalence of persistent low back pain as 12% in children and adolescents, 15% in adults, and 27% in the elderly (1-4).

From: Pain Diagnostics Associates, Niagara, Wisconsin and Spinal Diagnostics & Treatment Center, Daly City, California Address Correspondence: Vijay Singh, MD, 1601 Roosevelt Road, Niagara, WI 54151 E-mail: vs@wmpnet.net Disclaimer: There was no external funding in preparation of this manuscript. Conflict of Interest: None Manuscript received on 11/1/2005 Revision submitted on 03/16/2006 Accepted for publication on 03/16/2006

DeKompressor®, along with laser-assisted, endoscopic, and Nucleotome® disc decompressions. The indications for percutaneous lumbar disc decompression include low back and lower extremity pain caused by a symptomatic disc.

Internal disc disruptions and disc herniations are common causes of low back and/or lower extremity pain which may become chronic, if not diagnosed and treated. Annular tears lead to migration of the nuclear material and deranged internal architecture. In the chronically damaged intervertebral disc, leakage of nuclear material from annular tears can initiate, promote, and continue the inflammatory process and delay or stop recovery of vital

Duration of pain and its chronicity have been topics of controversy. Conventional beliefs are that most episodes of low back pain will be short-lived, with 80% to 90% of attacks resolving in about six weeks irrespective of the administration or type of treatment, and 5% to 10% of patients developing persistent back pain. However, this concept has been questioned, as the condition tends to relapse, so most patients will experience recurrent episodes. Modern evidence has shown that chronic, persistent low back pain in children and adults is seen in up to 60% of the patients, five years or longer after the initial episode (1, 7-11). Low back pain is also associated with significant economic, societal, and health impact (1, 12-23). Estimates and patterns of direct healthcare expenditures among the individuals with back pain in the United States have reached \$90.7 billion for the year 1998 alone (13). On average, individuals with back pain incur healthcare expenditures about 60% higher than individuals without back pain. It was esremaining intradiscal tissue.

The most often stated goal of central nuclear decompression is to lower the pressure in the nucleus and to allow room for the herniated fragment to implode inward.

Provocative discography prior to percutaneous lumbar disc decompression is recommended. Percutaneous disc decompression may result in a small number of complications but occasionally, these could be serious.

Key Words: Internal disc disruption, disc herniation, discogenic pain, percutaneous lumbar disc decompression, IDET®, nucleoplasty, LASE®, decompressor, nucleotome

timated that the cost of healthcare for patients with chronic pain might exceed the combined costs of treating patients with coronary artery disease, cancer, and AIDS (19).

Kuslich et al (24) identified intervertebral discs, facet joints, ligaments, fascia, muscles and nerve root dura as tissues capable of transmitting pain in the low back. Discogenic pain, facet joint pain and sacroiliac joint pain have been proven to be common causes of pain with proven diagnostic techniques (1, 25-28). Clinically, the intervertebral disc, can produce pain in the low back and lower extremities (1, 24-33). Intervertebral disc-related pain can be caused by structural abnormalities, such as disc degeneration or disc herniation; correspondingly, biochemical effects, such as inflammation and neurobiological processes may play a role. First to create widespread interest in the disc as a source of pain in American literature were Mixter and Barr (32) with their 1934 hallmark description of the herniated nucleus pulposus. Subsequently, within one year, in 1935 Mixter and Ayers (33) also demonstrated that radicular pain can occur without disc herniation. Internal disc disruption, or IDD, is a condition in which the internal architecture of the disc is disrupted but its external surface remains essentially normal (34).

Multiple percutaneously administered minimally invasive interventional techniques to achieve disc decompression have been described. Recently, percutaneous techniques are rapidly replacing traditional open surgery with discectomy, decompression, and fusion (35-39).

EVOLUTION AND EFFECTIVENESS

Although percutaneous access to the disc was first used in the 1950s to biopsy the disc using needles (2, 4), dissolving nuclear proteoglycans by the injection of chymopapain was the first percutaneous technique used to treat radicular pain caused by herniated nucleus pulposus (Table 1). Introduced in the 1960s by Lyman Smith (40), the procedure is still used in many countries. In the United States, however, catastrophic complications following inadvertent injection of chymopapain into the subarachnoid space dampened the early enthusiasm for this procedure.

Percutaneous access to the disc using endoscopic techniques was developed in the 1970s by Hijikata (41) in Japan and Kambin and Sampson (42) in the United States. Using a 7 mm cannulae placed into the center of a disc by a posterior-lateral approach, Hijikata "decompressed" the disc nucleus by manually removing nuclear material. Kambin and Sampson (42) described a similar technique, but gradually perfected the technique and approach to include removing herniated disc nucleus through one portal while viewing through an arthroscope placed from the contra-lateral side. Realizing central nuclear debulking was inadequate, in the 1980s, Kambin (43) developed arthroscopic techniques to access and remove posterior herniated fragments through a scope that included both working and viewing channels. Current techniques and equipment include 30 and 70 degree fiberoptic endoscopes, shavers to decompress the lateral recess and foramen, and specialized suction shavers to quickly remove nucleus. Some surgeons combine manual percutaneous decompression with bipolar radiofrequency to contract collagen fibers and coagulate granulation tissue within annular tears, low dose chymopapain (1000 u) to assist removal of the herniated nu-

cleus, and lasers to remove nucleus and bone (44).

Directly visualizing and removing disc herniations and decompressing the lateral recess and foramen was not appealing to many because of the large cannulae required for the instruments and optics and the added risks of removing tissue outside the relative safety of the disc nucleus. Because no one knew that the benefit of directly removing the herniated disc was better than simply decompressing the nucleus to relieve pain caused by a herniated disc, several methods were developed in the 1980s to remove central nuclear tissue through medium sized cannulae using either a cut and suck technique or nuclear vaporization using the heat generated by laser.

In 1984, Onik et al (45), a radiologist working with engineers from Surgical Dynamics, developed a method of removing nuclear material through a 2 mm probe introduced through a 2.5 mm cannula. The probe removed disc material by suctioning it into the enclosed guillotine-like cutting apparatus (45). Early reports of a 75% success rate lead to its wide-spread use, but its use declined after a randomized trial by Revel et al (46) published in 1993 compared chemonucleolysis with Automat-

Year	Primary Author	Contribution
1795	Bozzini	Employed candle endoscope to examine rectum & uterus
1879	Nitze	Utilized over heated glowing piece of platinum at tip of cystoscope
1906	Rosenheim	Used miniature electric lamp for better lighting and Breunig's electroscope
1963	Smith	Utilized intradiscal injections of chymopapain
1966	Hopkins	Incorporated rods lens system to improve resolution and illumination
1973	Kambin	Percutaneous insertion of Craig cannula into disc space during open laminectomy and discectomy
1975	Hijikata	Reported his use of percutaneous nucleotomy
1979	Bruhat	Published his use of lasers in laparoscopic surgery to dissect, coagulate and/or ablate (vaporize) tissues
1983	Friedman	Described his percutaneous discectomy technique
1985-1989	Onik	Reported his findings on the use of automated percutaneous lumbar discetomy (APLD)
1986	Choy	Performed the first human percutaneous laser disc decompression
1991	Obenchain	Reported laparoscopic lumbar discectomy technique
1995	Kleinpeter	Compared minimally invasive open lumbar disc surgery to percutaneous endoscopic lumbar discectomy
1998	Ditsworth	Employed endoscopy to pass completely through foramen into spinal canal (transforaminal)
2001	Singh	Reported the first study on the clinical efficacy of nucleoplasty

 Table 1. Timeline of Developments Minimally Invasive Surgical Techniques

ed percutaneous lumbar discectomy (APLD) and showed a 33% success rate. Another randomized controlled trial by Chatterjee et al (47) in 1995 reported a 29% success rate and also stifled the use of this technique.

The use of laser energy to vaporize nuclear material was introduced in 1986 by Peter Ascher and Daniel Choy. Their first device used a Nd-YAG, 1.06um laser via a 400-nm fiber through an 18 gauge needle placed percutaneously into the lumbar disc using a posterior lateral approach (48). Although their first series had less than a 30% satisfactory outcome at six months, subsequent studies reported 78.4% fair and good outcomes (49). Since its introduction, a variety of different lasers have been investigated for laser discectomy including YAG, KTP, holmium, argon, and carbon dioxide lasers. These devices use outer cannulae sizes of ~ 3 mm and usually include a fiberoptic channel for viewing. Due to differences in absorption, the energy requirements and the rate of application differ among the lasers, but most use approximately 1200 joules of energy per disc using a pulsating burst of energy. It is unknown how much disc material must be removed to achieve decompression. Therefore, protocols vary according to the length of treatment, but the laser is typically only activated for brief periods.

The real efficacy of the procedure is unknown because the literature is predominantly enthusiastic retrospective case series reports by the operating surgeon. For example, Ahn et al (50) reported symptomatic improvement in 88% of his 111 case series, Gronemeyer et al (51) reported a 73% success rate for eliminating or reducing back pain, and Choy et al (52) reported a 78% success rate at two to four year follow-up following laser decompression in 333 patients with contained herniated discs.

However, Gibson et al (53) published a Cochrane review of surgery for lumbar disc prolapse, which included a review of laser discectomy. The review aimed to determine the relative treatment effectiveness of laser discectomy compared to either no treatment, discectomy, or automated percutaneous discectomy. The reviewers identified 27 randomized controlled clinical trials pertaining to all surgeries, but none addressed laser discectomy. This review concluded that unless or until better scientific evidence is available, laser discectomy should be regarded as a research technique.

Technical advances in the use of the mid-sized cannulae approach to decompressing the nucleus have evolved to include newer techniques using even smaller cannulae. The early success of IDET in the late 1990s encouraged others to investigate disc decompression methods using smaller cannulae as well as devices that would be more acceptable to non-surgeons and not require expensive instrumentation.

The disc nucleoplasty procedure uses bipolar radiofrequency energy in a process referred to as coblation technology. The technique consists of multiple small electrodes that emit a fraction of the energy required by traditional radiofrequency energy systems. The result is that a portion of nucleus tissue is ablated with a lowtemperature plasma field of ionized particles. These particles have sufficient energy to break organic molecular bonds within tissue, creating small channels in the disc. The proposed advantage of this coblation technology is that the procedure provides for a controlled and highly localized ablation, resulting in minimal therapy damage to surrounding tissue.

Disc nucleoplasty is a relatively new technology and there is minimal

Table 2. Contraindications for percutaneous disc decompression

- Large, non-contained disc herniation, sequestration or extrusion.
- Equivocal results of provocative and analgesic discogram.
- Infection.
- Cauda Equina syndrome or newly developed signs of neurological deficit.
- Patients unable to understand informed consent protocol.
- Uncontrolled coagulopathy and bleeding disorders

published literature and no controlled trials. The advantage is that the probe can be introduced through a relatively small 17-gauge introducer needle. However, the amount of tissue that can be vaporized is probably less than other techniques. Unpublished animal studies showed vaporization of a small amount of disc tissue and, although advertised as a device that vaporized tissue without excessive rises in temperatures, one animal study concluded that destructive temperatures could be achieved (54). Similar to other optimistic early outcome series, case series outcomes report ~75 to 80% success rates with little or no morbidity in the treatment of radicular pain caused by lumbar disc protrusions (55). The clinical efficacy of nucleoplasty was first presented by Singh et al (56) at the Annual Meeting of the Florida Pain Society in 2001. Singh et al (57) later reported clinical outcome data from an uncontrolled case series of 80 patients with contained lumbar disc herniation who underwent DISC nucleoplasty. Overall, 75% of patients indicated a decrease in their pain scores 12 months after the procedure. Alexandre et al (58) retrospectively reported favorable results in 1,390 patients who underwent DISC nucleoplasty between 2001 and 2003. Cohen et al (59) reported on 16 patients with extremity and back pain undergoing either nucleoplasty alone or combined with IDET. The average decrease in VA score was less than 2 and only one of six patients who had only nucleoplasty had 50% or more pain relief. The authors concluded that neither procedure alone or in combination was ineffective.

Finally, the DeKompressor® Percutaneous Discectomy Probe was recently introduced for the intended use for aspiration of disc material during percutaneous discectomies in the lumbar, thoracic, and cervical regions of the spine. A 1.5 mm (17G) or 1.0 mm (19G) outer diameter cannula provides access to the disc space and serves as a channel for tissue removal. When activated, the probe rotates to create suction and removes nucleus pulposus through the cannula using early anecdotal and case series reviews report outcomes comparable to or better than nucleoplasty.

INDICATIONS AND CONTRAINDICATIONS

The purpose of lumbar disc decompression is to relieve leg pain, low back pain, or a combination of leg and low back pain caused by a symptomatic painful disc with reduction of intradiscal pressure. Contraindications are listed in Table 2.

PATHOPHYSIOLOGIC CONSIDERATIONS

Spinal pain is the result of a complex interplay of biochemical and biomechanical processes. Internal disc disruption and disc herniations are common causes of low back and/or lower extremity pain which may become chronic if not diagnosed and treated. Annular tears lead to migration of the nuclear material and derange internal architecture. In the chronically damaged intervertebral disc, leakage of nuclear material from annular tears can initiate, promote, and continue the inflammatory process and delay or stop recovery of vital remaining intradiscal tissue. Inflammatory chemicals from the response to a damaged disc may activate or injure the dorsal root ganglion. These prominent mediators include matrix metalloproteinases (MMP), phospholipase A2 (PLA2), cyclooxygenase (COX), prostaglandins, nitric oxide (NO), cytokines, and interleukins. Infiltration of macrophages and other inflammatory cells may promote neovascularization in the outer regions of the annulus allowing infiltration by inflammatory cell populations bringing additional cellular inflammatory initiators. Sensitization of the central nervous system has also been suggested to be a possible causative factor of chronicity in some spinal pain conditions. Disc herniation has been defined as displacement of the nucleus pulposus. The most uniformly accepted terminologies are as follows (Fig. 1):

- Disc protrusion—herniation in which the annulus bulges noticeably but is not ruptured, thus allowing no contact between the nucleus and the extra-discal space.
- Extrusion or incomplete prolapse—the annulus is ruptured

but any expelled nucleus is still attached to the rest of the disc.

Sequestered disc or complete prolapse—disc tissue is expelled from the disc and is no longer attached to it. Increased pressure from a displaced matrix stimulates nociceptors in the outer annulus. Because of the arrangement of the disc lamellae, the posterolateral portion of the disc is the most vulnerable for injury and herniations. The severity of symptoms does not always correlate with the extent of the herniation (60).

CLINICAL APPLICATIONS

Traditionally, decompression procedures, whether open or percutaneous, have been used to remove a herniated disc that is compressing neural structures and causing radicular pain and radiculopathy. Herniated discs, however, also include small 2 to 4 mm disc protrusions, and many interventionalists and surgeons even consider discogram-identified annular tears without a significant protrusion as a type of subligamentous protrusion. Whether patients with small protrusions or annular tears with axial greater than extremity pain are candidates for percutaneous decompression is debated, but both surgical endoscopy and percutaneous nucleotomy procedures are commonly used to treat this structural pathology.

Smaller protrusions are postulated to cause referred extremity pain due to neural inflammation and axial pain due to a combination of a sensitized outer annulus and increased outer annular tension (30). During surgical endoscopy, the most common finding is an inflamed outer annulus adjacent to the disc protrusion. Directly removing the herniated disc within the protrusion is the most logical goal for decreasing outer annular inflammation and pressure. The medium and smaller diameter techniques, however, were not designed to remove nucleus directly behind the protrusion and, unless the protrusion lies in the path of the posteriorlateral approach, directly removing the source of inflammation is not achieved. Several studies have, however, reported reduction in inflammatory cytokines in rabbits and in Petri dishes following nuclear laser heat vaporization and bipolar radiofrequency heat ablation (61).

The most often stated goal of central nuclear decompression is to lower the pressure in the nucleus and to allow room for the herniated fragment to implode inward. The theory postulates that intact outer annular fibers will be able to contract enough to reduce the tension on both the nerve root and annulus. While sounding logical, there is little proof this actually occurs. In fact, Delamarter et al (62) reviewed the MRI scans of 33 patients with radicular pain due to a disc herniation before and after APLD decompression and saw no measurable changes at six weeks.

The goal of lowering the pressure in the nucleus has been documented in cadaver and animal studies. Using 350 joules of laser energy delivered by a Nd-YAG laser, Yonezawa et al (63) vaporized central nuclear tissue in rabbit discs, creating a hole in the nucleus that, over an eight week period, gradually filled with fibrous tissue. The immediate effect was to lower the vertically measured intra-discal pressure by about 50%. Similarly, Choy and Altman (64) used 1000 J from a Nd:YaG, 1.32 micron laser delivered through a quartz fiber to lower the mean intradiscal pressure in cadaver discs by about 43%. Using nuclear coblation, Chen et al (65) showed a 100% drop in pressure in normal discs in young cadavers, but a negligible drop in pressure in degenerated discs after making six channels within each disc by advancing the Spine Wand (ablation) and retracting it (coagulation) with coblation energy.

Although nuclear pressure can be lowered by ablating central nuclear tissue, no one has actually measured the tensional forces in the outer annulus following nuclear ablation. Increasing nuclear pressure by injecting the disc with fluid will be reflected as a proportional increase in outer annular pressure when a radial annular tear extends to the outer annulus (66, 67). This increased pressure is probably analogous to compressing a well-hydrated nucleus and transmitting horizontal forces through the herniated nuclear ma-

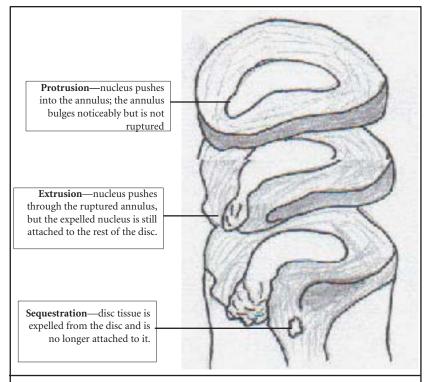

Fig. 1. Commonly understood disc herniation terminology

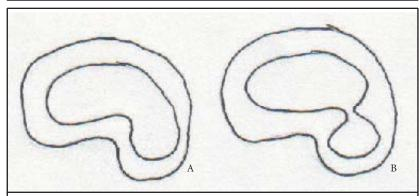

Fig. 2. This illustration shows the appearance of two different disc displacements. A-The wide neck herniation allows easy retraction of the herniation, making this patient an excellent candidate for PDD. B-The narrow neck herniation makes PDD more difficult.

terial to the outer annulus. There are, however, no studies that correlate the amount of nucleus removed with a decrease in tensional pressure on the outer annulus, and no one has studied how outcome correlates with the amount of nucleus removed. If more is not necessarily better, perhaps it would be preferable to use smaller needle techniques which remove less nucleus but lessen annular trauma caused by larger cannulae. In addition, Castro et al (68)

showed that for every gram of nucleus removed, the disc space narrows 1.42 mm and the disc bulge increases 0.45 mm. Since 4 to 5 grams is removed during APLD and only an estimated 1 gram is removed with the DeKompressor device and vaporized during nucleoplasty procedures, the consequence to longterm stability of the segment would argue for removing less if the outcome is similar.

Regardless of how much nucleus

is removed, it is prudent to remove the herniated nucleus within the protrusion and as close to the outer annulus as possible. By using a more lateral approach, one can place the introducer needles or cannulae in a more posterior position. Also, if one is careful not to damage the healthy annulus by not straying into the epidural space, one should be able to safely perform a more localized decompression. In this respect, herniations with a broad base should be easier and perhaps safer to decompress than narrow-necked herniations (Fig. 2). In addition, Castro et al (69) reported better outcomes following percutaneous laser discectomies, which he attributed to broad-based herniations. He felt that centrally decompressing this type of herniation allowed the "nucleus to more easily implode inward."

Before deciding which method to use, one should perform provocative discography followed by a post-discogram CT scan to assess the size and location of the annular tear or protrusion and to confirm that stimulating the annulus recreates the patient's typical pain. Although false positive discograms may confound the results in distressed patients with a low pain tolerance, categorizing positive discograms according to pressure criteria and using precise methods may help predict outcome (70-72). Ohnmeiss et al (73) reported a 70.7% success rate when APLD decompression was based on the results of a positive discogram and only a 44% success rate in cases where a discogram was not performed. Similarly, Botsford (74) found an overall success rate of 73% following posterior lumbar laser decompression. An abnormal CT discogram correlated with PLDD success in all patients treated (100%), whereas an abnormal MRI, CT, or myelogram correlated with success in 75% or less of patients' cases.

COMPLICATIONS

Percutaneous disc decompression has produced a small number of complications, despite the fact that the most recent studies indicate minimal risk when the procedure is performed by a skilled technician. Potential complications include: infections, bleeding, nerve damage, worsened pain, failure of technique, recurrence of herniation, paralysis, idiosyncratic reaction, anaphylaxis, and death.

Nerve root trauma can occur at the time of cannula placement. An appropriately trained physician performing the procedure with live imaging on a conscious patient is the best safeguard against this potential complication. Vascular injury can occur if the device comes into contact with an artery or vein. This is especially true when using heat, as it may cause necrosis at the vascular plexus of the endplate and cause potential nutritional deficits. Particular care should be taken to avoid puncture of the anterior annulus.

Complications specific to Nucleotome are as follows:

- The probe tip can be damaged or broken if it is forced against the vertebral endplates.
- The probe may become clogged with nucleus material during the procedure.
- The patient will feel radicular pain if the operator hits the anteriorly traversing nerve with the cannula.

Complications specific to LASE® include the following:

- In a study by Choy (75), discitis complications occurred in four out of 518 patients, giving a complication incidence rate of less than 1%.
- Farrar et al (76) reported a case of chronic discitis and vertebral osteomyelitis following laser decompression of the L4/5 disc for symptomatic disc protrusion in a 50-year-old Asian man.
- In a three month follow-up study on PLDD by McMillan et al (77), the incidence of new onset or worsening mechanical low back pain following PLDD was said to be 63%. However, no instances of infection, nerve injury, or clinical significant bleeding were identified.
- PLDD is generally evaluated with a complication rate of 0.5% using Nd-YAG laser (78).

Critical failure of a percutaneous

discectomy probe requiring surgical removal during disc decompression has been reported (35).

Complications of IDET include catheter breakage, nerve root injuries, post-IDET disc herniation, cauda equina syndrome, infection, epidural abscess, spinal cord damage, and osteonecrosis (1, 79-82).

CONCLUSION

Internal disc disruption and contained disc herniations are common causes of low back and/or lower extrem-3. ity pain, which may become chronic if not diagnosed in a timely manner. Percutaneous disc decompression has been shown to be effective in relieving pain due to symptomatic contained disc her-۵. niation. Consideration of various complications and proper patient selection improve the chances of procedure success. Reherniation, disc instability, and 5. potential for accelerated degeneration may be associated with percutaneous disc decompression procedures.

Provocative discography is essential as the diagnostic and confirmatory standard for discogenic pain. It allows interventionalists to evaluate the exact source of pain, the extent of the herniation, and whether the nuclear material is contained within the annulus.

AUTHOR AFFILIATION:

Vijay Singh, MD

Medical Director Pain Diagnostics Associates 1601 Roosevelt Road Niagara, Wisconsin 54151 Email: vs@wmpnet.net

Richard Derby, MD

Spinal Diagnostics & Treatment Center 901 Campus Dr., #312 Daly City, CA 94015 Division of Physical Medicine and Rehabilitation Stanford University Medical Center 300 Pasteur Dr. Stanford, CA 94305 Email: rderby@spinaldiagnostics.com

References

- Boswell MV, Shah RV, Everett CR, Sehgal N, Mckenzie-Brown AM, Abdi S, Bowman RC, Deer TR, Datta S, Colson JD, Spillane WF, Smith HS, Lucas-Levin LF, Burton AW, Chopra P, Staats PS, Wasserman RA, Manchikanti L. Interventional techniques in the management of chronic spinal pain: Evidencebased practice guidelines. *Pain Physician* 2005; 8:1-47.
- 2. Bressler HB, Keyes WJ, Rochon PA, Badley E. The prevalence of low back pain in the elderly. A systemic review of the literature. *Spine* 1999; 24:1813-1819.
 - Lawrence RC, Helmick CG, Arnett FC. Estimates of the prevalence of arthritis and selected musculoskeletal disorders in the United States. *Arthritis Rheum* 1998; 41:778-799.
 - Cassidy JD, Carroll LJ, Cotê P: The Saskatchewan Health and Back Pain Survey. The prevalence of low back pain and related disability in Saskatchewan Adults. *Spine* 1998; 23:1860-1867.
 - Walker BF, Muller R, Grant WD. Low back pain in Australian adults: Prevalence and associated disability. *J Manipulative Physiol Ther* 2004; 27:238-244.
 - Guo HR, Tanaka S, Halperin WE, Cameron LL. Back pain prevalence in US industry and estimates of lost workdays. *Am J Public Health* 1999; 89:1029-1035.
 - Enthoven P, Skargren E, Oberg B. Clinical course in patients seeking primary care for back or neck pain: A prospective 5-year follow-up of outcome and health care consumption with subgroup analysis. *Spine* 2004; 29:2458-2465.
- 8. Sjolie AN. Persistence and change in nonspecific low back pain among adolescents: A 3-year prospective study. *Spine* 2004; 29:2452-2457.
- 9. Brattberg G. Do pain problems in young school children persist into early adulthood? A 13-year follow-up. *Eur J Pain* 2004; 8:187-199.
- co. Elders LA, Burdorf A. Prevalence, incidence, and recurrence of low back pain in scaffolders during a 3-year follow-up study. Spine 2004; 29:E101-E106.
- Smith BH, Elliott AM, Hannaford PC, Chambers WA, Smith WC. Factors related to the onset and persistence of chronic back pain in the community: results from a general population followup study. *Spine* 2004; 29:1032-1040.
- 12. Latza U, Kohlmann T, Deck R, Raspe H. Can health care utilization explain the association between socioeconomic status and back pain? *Spine* 2004; 29: 1561-1566.
- 13. Luo X, Pietrobon R, Sun SX, Liu GG,

Hey L. Estimates and patterns of direct health care expenditures among individuals with back pain in the United States. *Spine* 2004; 29:79-86.

- 14. McGorry RW, Webster BS, Snook SH, Hsiang SM. The relation between pain intensity, disability, and the episodic nature of chronic and recurrent low back pain. *Spine* 2000; 25:834-841.
- Leigh JP, Markowitz SB, Fahs M, Shin C, Landrigan PJ. Occupational injury and illness in the United States. Estimates of costs, morbidity, and mortality. Arch Intern Med 1997; 157:1557-1568.
- Freedman VA, Martin LG, Schoeni RF. Recent trends in disability and functioning among older adults in the united states. JAMA 2002; 288:3137-3146.
- Eriksen J, Sjogren P, Ekholm O, Rasmussen NK. Health care utilization among individuals reporting long-term pain: an epidemiological study based on Danish National Health Surveys. *Eur J Pain* 2004; 8:517-523.
- Turner JA, Franklin G, Heagerty PJ, Wu R, Egan K, Fulton-Kehoe D, Gluck JV, Wickizer TM. The association between pain and disability. *Pain* 2004; 112:307-314.
- 19. Hough J. Estimating the health care utilization costs associated with people with disabilities: Data from the 1996 Medical Expenditure Panel Survey (MEPS). Annual Meeting of the Association for Health Services Research, Los Angeles, California, 2000.
- Bell G, Kidd D, North R. Cost-effectiveness analysis of spinal cord stimulation in treatment of failed back surgery syndrome. *J Pain Symp Manage* 1997; 13: 286-295.
- de Lissovoy G, Brown RE, Halpern M, Hassenbusch SJ, Ross E. Cost-effectiveness of long-term intrathecal morphine therapy for pain associated with failed back surgery syndrome. *Clin Ther* 1997; 19:96-112.
- 22. Turk DC. Clinical effectiveness and cost effectiveness of treatments for patients with chronic pain. *Clin J Pain* 2002; 18: 355-365.
- 23. Walker BF, Muller R, Grant WD. Low back pain in Australian adults: the economic burden. *Asia Pac J Public Health* 2003; 15:79-87.
- 24. Kuslich SD, Ulstrom CL, Michael CJ. The tissue origin of low back pain and sciatica: A report of pain response to tissue stimulation during operation on the lumbar spine using local anesthesia. Orthop Clin North Am 1991; 22:181-187.
- 25. Bogduk N, McGuirk B (eds). Causes and sources of chronic low back pain. In Medical Management of Acute and Chronic Low Back pain. An Evidence-Based Approach: Pain Research and

Clinical Management, Vol. 13, Elsevier 39. Science BV, Amsterdam, 2002, pp 115-126.

- 26. Bogduk N. Low back pain. In *Clinical Anatomy of the Lumbar Spine and Sacrum*, ed 3. Churchill Livingstone, New York, 1997, pp 187-214.
- 27. Pang WW, Mok MS, Lin ML, Chang DP, Hwang MH. Application of spinal pain mapping in the diagnosis of low back pain—analysis of 104 cases. Acta Anaesthesiol Sin 1998; 36:71-74.
- 28. Manchikanti L, Singh V, Pampati V, Damron K, Barnhill R, Beyer C, Cash K. Evaluation of the relative contributions of various structures in chronic low back pain. *Pain Physician* 2001; 4:308-316.
- 29. Ohtori S, Takahashi K, Chiba T, Yamagata M, Sameda H, Moriya H. Sensory innervation of the dorsal portion of the lumbar intervertebral discs in rats. Spine 2001; 26:946-950.
- 30. O'Neill CW, Kurgansky ME, Derby R, Ryan DP. Disc stimulation and patterns of referred pain. *Spine* 2002; 27:2776-2781.
- 31. Derby R, Eek B, Lee SH, Seo S, Kim BJ. Comparison of intradiscal restorative injections and intradiscal electrothermal treatment (IDET) in the treatment of low back pain. *Pain Physician* 2004; 7:63-66.
- 32. Mixter WJ, Barr JS. Rupture of the intervertebral disc with involvement of the spinal canal. *N Eng J Med* 1934; 211:210-215.
- 33. Mixter WJ, Ayers JB. Herniation or rupture of the intervertebral disc into the spinal canal. *N Engl J Med* 1935; 213: 385-395.
- 34. Crock HV. Isolated lumbar disc resorption as a cause of nerve root canal stenosis. *Clin Orthop* 1976; 115:109-115.
- Domsky R, Goldberg ME, Hirsch RA, Scaringe D, Torjman MC. Critical failure of a percutaneous discectomy probe requiring surgical removal during disc decompression. *Reg Anesth Pain Med* 2006; 31:177-179.
- Ahn Y, Lee SH, Park WM, Lee HY, Shin SW, Kang HY. Percutaneous endoscopic lumbar discectomy for recurrent disc herniation: Surgical technique, outcome, and prognostic factors of 43 consecutive cases. *Spine* 2004;29:E326-E332.
- 37. Cragg A, Carl A, Casteneda F, Dickman C, Guterman L, Oliveira C. New percutaneous access method for minimally invasive anterior lumbosacral surgery. *J Spinal Disord Tech* 2004;17:21-28.
- Benz RJ, Garfin SR. Current techniques of decompression of the lumbar spine. *Clin Orthop Relat Res* 2001; 384:75-81.

- . Yeung AT, Tsou PM. Posterolateral endoscopic excision for lumbar disc herniation: surgical technique, outcome, and complications in 307 consecutive cases. *Spine* 2002; 27:722-731.
- Smith L, Garvin PJ, Gesler RM, Jennings RB. Enzyme dissolution of the nucleus pulposus. *Nature* 1963; 198:1311-1312.
- Hijikata S. An experimental study on the reactive changes after disc injuries. *Nippon Seikeigeka Gakkai Zasshi* 1970; 44: 135-152.
- Kambin P, Sampson S. Posterolateral percutaneous suction-excision of herniated lumbar intervertebral discs. Report of interim results. *Clin Orthop Relat Res* 1986; 207: 37-43.
- Kambin P. Arthroscopic microdiskectomy. *Mt Sinai J Med* 1991; 58: 159-164.
- Yeung AT, Yeung CA. Advances in endoscopic disc and spine surgery: Foraminal approach. *Surg Technol Int* 2003; 11: 255-263.
- 45. Onik G, Maroon J, Day A, Helms C. Automated percutaneous discectomy: Preliminary experience. *Acta Neurochir Suppl (Wien)*, 1988; 43: 58-62.
- 46. Revel M, Payan C, Vallee C, Laredo JD, Lassale B, Roux C, Carter H, Salomon C, Delmas E, Roucoules J, Beauvais C, Savy JM, Chicheportiche V, Bourgeois P, Smadja M, Hercot O, Wybier M, Cagan G, Blum-Boisgard C, Fermanian J. Automated percutaneous lumbar discectomy versus chemonucleolysis in the treatment of sciatica. A randomized multicenter trial. *Spine* 1993; 18:1-7.
- 47. Chatterjee S, Foy PM, Findlay GF. Report of a controlled clinical trial comparing automated percutaneous lumbar discectomy and microdiscectomy in the treatment of contained lumbar disc herniation. Spine 1995; 20: 734-738.
- Choy DS, Case RB, Fielding W, Hughes J, Liebler W, Ascher P. Percutaneous laser nucleolysis of lumbar disks. N Engl J Med 1987; 317: 771-772.
- Choy DS. Percutaneous laser disc decompression (PLDD): 352 cases with an 8 1/2-year follow-up. *J Clin Laser Med Surg* 1995; 13: 17-21.
- Ahn Y, Lee SH, Lee SC, Shin SW, Chung SE. Factors predicting excellent outcome of percutaneous cervical discectomy: analysis of 111 consecutive cases. *Neuroradiology* 2004; 46:378-384.
- Gronemeyer DH, Buschkamp H, Braun M, Schirp S, Weinsheimer PA, Gevargez A. Image-guided percutaneous laser disk decompression for herniated lumbar disks: a 4-year follow-up in 200 patients. *J Clin Laser Med Surg* 2003; 21: 131-138.
- 52. Choy DS, Ascher PW, Ranu HS, Saddekni S, Alkaitis D, Liebler W, Hughes J,

Diwan S, Altman P. Percutaneous laser disc decompression. A new therapeutic modality. *Spine* 1992; 17: 949-956.

- 53. Gibson JN, Grant IC, Waddell G. Surgery for lumbar disc prolapse. *Cochrane Database Syst Rev* 2000; (3):CD001350.
- 54. Nau WH, Diederich CJ. Evaluation of temperature distributions in cadaveric lumbar spine during nucleoplasty. *Phys Med Biol* 2004; 49: 1583-1594.
- 55. Nardi PV, Cabezas D, Cesaroni A. Percutaneous cervical nucleoplasty using coblation technology. Clinical results in fifty consecutive cases. *Acta Neurochir Suppl* 2005; 92:73-78.
- 56. Singh V, Piryani C, Liao K, Nieschulz S. Percutaneous Disc Decompression Using Nucleoplasty. In *Proceedings of the Annual Meeting of the Florida Pain Society*, Miami, June 2001.
- Singh V, Piryani C, Liao K. Role of percutaneous disc decompression using coblation in managing chronic discogenic low back pain: A prospective, observational study. *Pain Physician* 2004; 7: 419-425.
- Alexandre A, Coro L, Azuelos A, Pellone M. Percutaneous nucleoplasty for discoradicular conflict. *Acta Neurochir Suppl* 2005. 92: 83-86.
- 59. Cohen SP, Williams S, Kurihara C, Griffith S, Larkin TM. Nucleoplasty with or without intradiscal electrothermal therapy (IDET) as a treatment for lumbar herniated disc. *J Spinal Disord Tech* 2005; 18:S119-S124.
- Ohnmess DD, Vanharanta H, Ekholm J. Degree of disc disruption and lower extremity pain. Spine 1997;22:1600-1605.
- Iwatsuki K, Yoshimine T, Sasaki M, Yasuda K, Akiyama C, Nakahira R. The effect of laser irradiation for nucleus pulposus: An experimental study. *Neurol Res* 2005; 27:319-323.
- 62. Delamarter RB, Howard MW, Goldstein T, Deutsch AL, Mink JH, Dawson EG. Percutaneous lumbar discectomy. Preoperative and postoperative magnetic resonance imaging. *J Bone Joint Surg Am* 1995; 77: 578-584.
- 63. Yonezawa T, Onomura T, Kosaka R, Miy-

aji Y, Tanaka S, Watanabe H, Abe Y, Imachi K, Atumi K, Chinzei T, Mabuchi. K, Fujimasa I. The system and procedures of percutaneous intradiscal laser nucleotomy. *Spine* 1990; 15: 1175-1185.

- 64. Choy D, Altman P. Fall of intradiscal pressure with laser ablation. *Spine State Art Rev* 1993; 7:23-29.
- 65. Chen YC, Lee SH, Chen D. Intradiscal pressure study of percutaneous disc decompression with nucleoplasty in human cadavers. *Spine* 2003; 28:661-665.
- 66. Maroon JC. Current concepts in minimally invasive discectomy. *Neurosurgery* 2002; 51:S137-S145.
- 67. Lee SH, Derby R, Chen Y, Seo KS, Kim MJ. In vitro measurement of pressure in intervertebral discs and annulus fibrosus with and without annular tears during discography. *Spine J* 2004; 4: 614-618.
- 68. Castro WH, Halm H, Rondhuis J. The influence of automated percutaneous lumbar discectomy (APLD) on the bio-mechanics of the lumbar intervertebral disc. An experimental study. *Acta Orthop Belg* 1992; 58: 400-405.
- 69. Castro WH, Jerosch J, Hepp R, Schulitz KP. Restriction of indication for automated percutaneous lumbar discectomy based on computed tomographic discography. *Spine* 1992; 17:1239-1243.
- 70. Derby R, Howard MW, Grant JM, Lettice JJ, Van Peteghem PK, Ryan DP. The ability of pressure-controlled discography to predict surgical and nonsurgical outcomes. *Spine* 1999; 24:364-371.
- Derby R, Kim BJ, Lee SH, Chen Y, Seo KS, Aprill C. Comparison of discographic findings in asymptomatic subject discs and the negative discs of chronic LBP patients: Can discography distinguish asymptomatic discs among morphologically abnormal discs? *Spine J* 2005; 5: 389-394.
- 72. Derby R, Lee SH, Kim BJ, Chen Y, Aprill C, Bogduk N. Pressure-controlled lumbar discography in volunteers without low back symptoms. *Pain Med* 2005; 6:

213-221.

- 73. Ohnmeiss DD, Guyer RD, Hochschuler SH. Laser disc decompression. The importance of proper patient selection. *Spine* 1994; 19:2054-2058.
- 74. Botsford, JA. Radiological considerations: patient selection for percutaneous laser disc decompression. J Clin Laser Med Surg 1994; 12: 255-259.
- 75. Choy DS. Percutaneous laser disc decompression (PLDD): twelve years' experience with 752 procedures in 518 patients. J Clin Laser Med Surg 1998; 16: 325-331.
- Farrar MJ, Walker A, Cowling P. Possible salmonella osteomyelitis of spine following laser disc decompression. *Eur Spine J* 1998; 7:509-511.
- 77. McMillan MR, Patterson PA, Parker V. Percutaneous laser disc decompression for the treatment of discogenic lumbar pain and sciatica: a preliminary report with 3-month follow-up in a general pain clinic population. *Photomed Laser Surg* 2004; 22:434-438.
- Hellinger J. Complications of non-endoscopic percutaneous laser disc decompression and nucleotomy with the neodymium: YAG laser 1064 nm. *Photomed Laser Surg* 2004; 22:418-422.
- 79. Lee J, Lutz GE, Campbell D, Rodeo SA, Wright T. Stability of the lumbar spine after intradiscal electrothermal therapy. *Arch Phys Med Rehabil* 2001; 82: 120-122.
- Djurasovic M, Glassman SD, Dimar JR 2nd, Johnson JR. Vertebral osteonecrosis associated with the use of intradiscal electrothermal therapy: a case report. *Spine* 2002; 27:E325-E328.
- Scholl BM, Theiss SM, Lopez-Ben R, Kraft M. Vertebral osteonecrosis related to intradiscal electrothermal therapy: a case report. *Spine* 2003; 28:E161-E164.
- Cohen SP, Larkin T, Abdi S, Chang A, Stojanovic M. Risk factors for failure and complications of intradiscal electrothermal therapy: a pilot study. *Spine* 2003; 28:1142-1147.