Systematic Review

Perspective: A Proposed Diagnostic and Treatment Algorithm for Management of Lumbar Spinal Stenosis: An Integrated Team Approach

Ajay Antony, MD¹, John Stevenson, MD¹, Troy Trimble, DO¹, and Jon Block, PhD²

From: 'The Orthopaedic Institute, Gainesville, FL; 'Jon Block, PhD Consulting

> Address Correspondence: Jon Block, PhD 2210 Jackson Street, #401 San Francisco, CA 94115 E-mail: jb@drjonblock.com

Disclaimer: Preparation of this manuscript was supported by Boston Scientific Neuromodulation (Valencia, CA).

Conflict of interest: Drs. Antony and Block are consultants for Boston Scientific. Each other author certifies that he or she, or a member of his or her immediate family, has no commercial association (i.e., consultancies, stock ownership, equity interest, patent/licensing arrangements, etc.) that might pose a conflict of interest in connection with the submitted manuscript.

Manuscript received: 07-09-2022 Revised manuscript received: 08-16-2022 Accepted for publication: 10-10-2022

Free full manuscript: www.painphysicianjournal.com **Background:** Newly-introduced minimally invasive interventions have filled a gap between conservative care and open surgical procedures in the treatment and management of lumbar spinal stenosis (LSS), allowing expanded access to patient care. This spectrum of care involves an important interplay between advanced practice providers, interventional pain physicians, and spine surgeons.

Objectives: Using an integrated team approach starting with history taking; static and dynamic imaging; and conservative care, we developed a simple, understandable clinical algorithm that serves as a foundation for physicians to confidently make objective decisions regarding diagnosing and treating LSS throughout the entire clinical course of the condition. We believe this could potentially lead to more efficient and effective care for patients suffering from LSS with neurogenic claudication.

Methods: A decision tree approach was utilized with "either/or" choices at each branch or node in the algorithm. Activities are divided into examination procedures and corresponding treatment interventions. Symptom and radiographic severity grading as well as assessing clinical status employed published validated standards. Commensurate treatment choices were selected based on published LSS-specific clinical practice guidelines and/or meta-analyses.

Results: This algorithm recommends a systematic rule set for LSS diagnostic and treatment options. Initially, LSS symptom severity is graded based on the patient's pain relief with spinal flexion. This is correlated with radiographic severity assessment graded as mild, moderate, or severe. Radiographic severity combined with dynamic imaging prescribes a choice of treatment options and a risk/benefit discussion with the patient. These options include conservative management, minimally invasive methods such as interspinous process decompression, and more invasive surgical procedures such as laminectomy for increasing grades of radiographic severity.

Limitations: Understanding that each patient with LSS is managed on a case-by-case basis, the treatment options recommended by this algorithm should be considered "soft guidance." As such, integrated team/patient consultation is recommended to ensure maximum clinical benefit. A risk/ benefit assessment and discussion should be performed with each individual patient.

Conclusions: Our proposed algorithm offers an easy-to-use clinical tool and general foundation for identifying, evaluating, and treating patients with intermittent neurogenic claudication associated with LSS.

Key words: Lumbar spinal stenosis, neurogenic claudication, minimally invasive, interspinous spacer, decompression, algorithm

Pain Physician 2022: 25:E1467-E1474

he recent introduction of several minimally invasive interventions has substantially narrowed the treatment gap in the continuum

of options for lumbar spinal stenosis (LSS). Previously, these were limited to conservative management, epidural steroid injections, and open decompressive laminectomy when symptoms became severe and intractable (1-3). Patients with more moderate disease, both clinically and radiographically, in whom conservative care had failed, were left with few options (4). The current availability of interventions that provide evidence-based clinical benefit earlier in the treatment continuum is timely. Indeed, new studies suggest that prolonged neurological compression with LSS is associated with poor surgical outcomes, underscoring the need to intervene earlier in the disease process (5).

The commercial availability of minimally invasive, nonfusion treatment options for LSS, such as interspinous process decompression (IPD) which uses a standalone spacer, and percutaneous image-guided lumbar decompression (PILD), has broadened the practitioner base for these procedures to include interventionalists with specialties in pain medicine and neuroradiology. Consequently, a valuable recommendation has been proposed to establish a fundamental diagnostic and treatment algorithm to assist in guiding LSS procedural choices and options based on different clinical and radiographic severity stages of LSS (6).

In response to this recommendation, we employed an integrated team approach, merging expertise in musculoskeletal imaging, interventional pain management, and spine surgery to develop a simple, easy-to-use algorithm, facilitated by advanced practice providers, that would serve as a foundation for clinical decision making in managing LSS throughout the continuum of care.

METHODS

This report's primary purpose was to develop a simple, understandable clinical algorithm to serve as a foundation for physicians to confidently make objective decisions regarding diagnosing and treating LSS throughout the entire clinical course of the condition. To address the multifactorial clinical and biomechanical aspects of LSS, we assembled a team of specialists to integrate existing knowledge regarding LSS diagnosis and the full spectrum of interventional options with the objective of maximizing clinical benefit and efficiency of care.

Our proposed algorithm recommends a systematic rule set for LSS diagnostic and treatment decisions based on unambiguous alternatives and clear stopping rules (7). A decision tree approach was utilized with "either/ or" choices at each branch or node in the algorithm which progresses logically in a temporal fashion (Fig. 1). Activities are divided into examination procedures and corresponding treatment interventions. Diagnostic and clinical assessment queries are represented in the algorithm as diamonds, with corresponding symptom severity grading and treatment options shown as rectangles.

Symptom and radiographic severity grading, as well as assessing clinical changes, employed published validated standards. Commensurate treatment choices were selected based on published LSS-specific clinical practice guidelines and/or meta-analyses to support each option.

RESULTS

Diagnostic Characteristics

The objective of the initial patient encounter and team consultation is to undertake a thorough clinical assessment and examination to determine the likelihood and duration of possible LSS symptoms (Fig. 1, Box 1). The clinical hallmark of LSS is neurogenic claudication, defined as a constellation of symptoms that occur intermittently and involve the back, buttocks, groin, and anterior thigh, as well as radiating pain down the posterior aspect of the leg to the feet (8,9). Patient discomfort is often described as a cramping or burning feeling with symptoms distributed unilaterally or bilaterally. The patient may suffer concomitant back pain, although lower extremity pain and discomfort is usually the more bothersome clinical feature (10).

A distinguishing clinical attribute of neurogenic claudication with LSS is its relationship to the patient's posture, where prolonged lumbar extension increases and flexion decreases pain onset and severity. Symptoms progressively worsen when standing or walking and are relieved by sitting and bending forward (8). The "shopping cart sign" or "simian stance," with the patient walking in a flexed or stooped position to relieve or reduce symptoms, is a common neurogenic claudication indicator in LSS (11).

Patients may also complain of radicular symptoms, with sharp lower extremity pain. Leg pain is described as severe and radicular in distribution, and almost always presents with postural aggravation during lumbar extension (8,11). This can occur with peripheral spinal column stenosis, with impingement of transiting nerves in the lateral recess, or exiting nerves in the neural foramen.

Patients demonstrating the foregoing constellation of signs and symptoms for greater than 6 months can be classified diagnostically as exhibiting LSS (Fig. 1, Box 2).

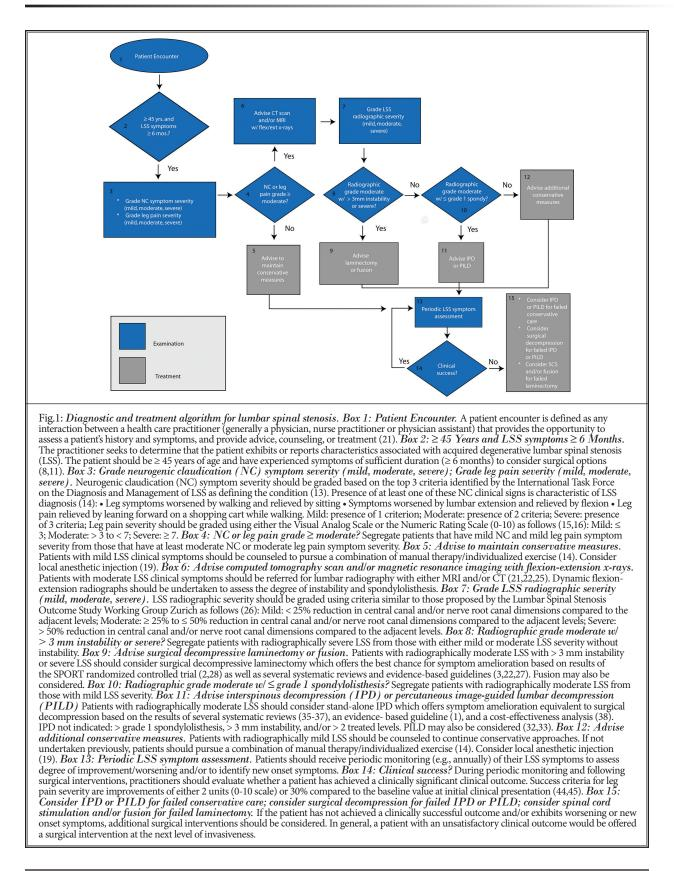

Symptom Severity Assessment

Following an initial diagnosis of LSS, the subsequent clinical decision pathway involves evaluating the severity of LSS symptoms (Fig. 1, Box 3) as a means of guiding and recommending treatment options.

This algorithm recommends a simple 2-part symptom severity determination of neurogenic claudication and leg pain (12). Neurogenic claudication severity should be based on the top 3 diagnostic consensus criteria validated by the International Taskforce on the Diagnosis and Management of LSS (13). These cardinal features of LSS-associated neurogenic claudication include:

- Leg symptoms worsened by walking and relieved by sitting
- Symptoms worsened by lumbar extension and relieved by flexion
- Leg pain relieved by leaning forward on a shopping cart while walking.

The presence of at least one of these clinical signs is considered diagnostically characteristic of LSS (14). Neurogenic claudication severity should be graded as follows:

Mild: presence of 1 criterion Moderate: presence of 2 criteria Severe: presence of 3 criteria.

It should be emphasized that if a patient does not experience symptom relief upon lumbar flexion, they have clinically severe LSS and are not a candidate for minimally invasive interventions.

Coincident with the determination of neurogenic claudication severity, leg pain severity should be graded using either the Visual Analog Scale or the 11-point Numeric Rating Scale and based on current clinical guidance, the severity should be graded as follows (15,16):

Mild: ≤ 3 Moderate: > 3 to < 7Severe: ≥ 7 .

Primary Interventions

After determining LSS symptom severity, patients can be dichotomized as those with mild neurogenic claudication and mild leg pain severity from those with at least moderate neurogenic claudication or moderate leg pain severity (Fig. 1, Box 4).

Patients with overall mild LSS clinical symptoms should be counseled to pursue conservative care, consisting of medications (e.g., nonsteroidal anti-inflammatory drugs), physical therapy, lifestyle modifications, localized spinal injections, and multidisciplinary rehabilitation (11). A systematic Cochrane Review of nonoperative management strategies for patients with neurogenic claudication and imaging-confirmed LSS concluded that there was insufficient evidence to recommend any specific type of nonsurgical treatment for LSS (17). However, recent trials suggest a structured and supervised conservative management regimen consisting of a combination of manual therapy and individualized exercises provide effective short-term clinical benefit and symptom amelioration (Fig. 1, Box 5) (14,18). Local anesthetic injection may also be considered (19,20).

Using advanced imaging modalities, such as magnetic resonance imaging (MRI) and/or computed tomography, should be reserved for patients with at least moderate LSS clinical symptoms (Fig. 1, Box 6) (21,22). In these patients, imaging provides definitive diagnostic confirmation of LSS as well as indirect visualization of the severity, location, and extent of anatomical degeneration (23,24). These studies are particularly helpful in procedural planning for patients considering invasive interventions for LSS (11). MRI, which allows examination of the size, shape, and anatomic associations between spinal and neural elements, is currently the recommended method for confirming an LSS diagnosis (23,24). Dynamic flexion and extension radiographs are also recommended for completely evaluating associated spondylolisthesis and instability and for procedural planning purposes, particularly with respect to the selection of and preparation for minimally invasive interventions (25). It is known that static imaging such as MRI may underestimate the degree of spondylolisthesis and while facet joint fluid may be an indicator of instability, a flexion-extension film provides necessary confirmation.

LSS radiographic severity should be graded using criteria similar to those proposed by the Lumbar Spinal Stenosis Outcome Study Working Group Zurich as follows (Fig. 1, Box 7) (26):

Mild: < 25% reduction in central canal and/or nerve root canal dimensions compared to the adjacent levels

Moderate: \geq 25% to \leq 50% reduction in central canal and/or nerve root canal dimensions compared to the adjacent levels

Severe: > 50% reduction in central canal and/or nerve root canal dimensions compared to the adjacent levels.

Following the determination of LSS radiographic severity, patients can be dichotomized as those with radiographically severe LSS from those with radiographically mild or moderate LSS severity without instability (Fig.1, Box 8).

Based on surgical consultation, patients with radiographically moderate LSS with instability or severe LSS may consider undergoing surgical decompressive laminectomy or fusion (Fig.1, Box 9). Laminectomy has long been recognized as the "gold standard" surgical treatment for LSS when symptoms become severe and intractable and anatomical degeneration is advanced (2,3,22,27,28). However, 2 Cochrane systematic reviews have challenged the purported effectiveness of this procedure (29,30). A recently-published, large observational study utilizing propensity score matching had a contrary finding: surgical treatment is superior to nonoperative care for patients with LSS (31). Surgical decompression can be achieved using an open procedure alone or with interlaminar stabilization as well as with numerous minimally invasive approaches, including with indirect imaging guidance (1,3).

Patients can be further dichotomized as those with radiographically moderate LSS from those with radiographically mild LSS severity (Fig.1, Box 10).

Patients with radiographically moderate LSS may consider undergoing IPD or PILD (Fig.1, Box 11) (32,33). IPD (SuperionTM device, Boston Scientific) features a nonfusion, stand-alone, minimally invasive procedure that utilizes an interspinous spacer implanted with fluoroscopic guidance under monitored anesthesia care (1,6,34). IPD is indicated for use in patients suffering from neurogenic claudication with confirmed evidence of either a thickened ligamentum flavum, narrowed lateral recess, and central canal and/or foraminal narrowing. It is not indicated in patients where plain radiographs indicate > grade 1 spondylolisthesis, or where dynamic flexion-extension films show > 3 mm instability, and/or > 2 treated levels.

The published compendium of literature shows that IPD offers symptom amelioration equivalent to surgical decompression based on the results of several systematic reviews (35-37), an evidence-based guideline (1), and a cost-effectiveness analysis (38). Additionally, 5-year follow-up findings from an investigational device exemption randomized controlled trial of IPD demonstrated durable clinical benefit and a reduction in reoperation rates (39), a consistent decrease in the prevalence of opioid use (40), and an improvement in quality of life in patients with moderate LSS (41). Realworld registry data of commercial IPD usage have corroborated the clinical benefits achieved in the clinical trial setting (42). Quantitative imaging studies show no association of IPD with sagittal alignment that can occur with other devices such as fusion clamps, which can alter the natural biomechanics of the joint complex.

PILD (mild[®] procedure, Vertos Medical) is a minimally invasive outpatient procedure to treat central canal LSS related to a hypertrophied ligamentum flavum with good clinical results (43). However, PILD is not indicated for patients with foraminal or lateral recess LSS as a contributing factor.

Patients with radiographically mild LSS should be counseled to pursue a resumption of conservative care (Fig.1, Box 12). If not undertaken previously, these patients should be offered a structured and supervised conservative management regimen consisting of a combination of manual therapy and individualized exercises (14).

Clinical Success Criteria

Irrespective of initial LSS symptoms and radiographic severity assessment or primary intervention, a concerted effort should be undertaken to periodically evaluate all patients to assess the magnitude of symptom changes and whether additional tests or procedures are warranted (Fig.1, Box 13). The treatment goal should be to realize clinically significant improvements within 12 months of the index intervention.

During periodic monitoring and following surgical interventions, practitioners should evaluate whether patients have achieved a clinically significant clinical outcome (Fig.1, Box 14). At a minimum, patients should be queried regarding the current severity of their leg pain. Patients who have a clinically significant positive response to leg pain severity demonstrate improvements of either 2 units (0-10 scale) or 30% compared to the baseline value at initial clinical presentation (44,45).

Secondary Interventions

We recommend additional multidisciplinary team consultation for patients that fail to realize a clinically significant improvement and/or exhibit worsening or new onset symptoms. Additional surgical interventions may be recommended, proceeding to the next level of invasiveness in most cases (Fig.1, Box 15). Thus, a patient with continued unsatisfactory outcomes with conservative care would proceed to IPD or PILD, while those experiencing a lack of success with IPD or PILD would proceed to laminectomy, and so forth. One caveat to this pathway would be the revision of a previous laminectomy converted to fusion. Evidence is emerging to suggest that adding fusion to decompression alone does not offer additional clinical benefit and carries a higher risk of surgical complications (46-48).

DISCUSSION

The Pain Management Best Practices Inter-Agency Task Force was convened in 2019 by the US Department of Health and Human Services to address acute and chronic pain in response to the ongoing opioid crisis (49). Indeed, it has been demonstrated that opioids offer little clinical benefit by way of pain reduction or functional improvement in patients with neurogenic claudication associated with LSS (50,51). Consequently, the task force emphasized an individualized, patientcentered approach based on establishing a therapeutic alliance with a multidisciplinary team using a multimodal treatment approach focused on proper diagnosis and measurable outcomes in quality of life, functionality and activities of daily living.

We employed an integrated team approach to merge expertise in musculoskeletal imaging, interventional pain management, and spine surgery to develop a pragmatic LSS clinical algorithm to improve diagnostic efficiency and maximize clinical benefit. The LSS diagnostic and treatment algorithm presented herein provides a basic foundation for making procedural decisions related to the management of patients with LSS. We recognize that many decisions regarding the diagnosis and treatment of patients with LSS require subtle determinations about the appropriate clinical pathway that cannot be addressed via "black-and-white" choices in an algorithm. Indeed, many LSS patients tend to be older with multiple contributory spinal conditions that can act as pain generators. That said, the current algorithm specifically focuses on identifying those patients where the primary concern is intermittent neurogenic claudication, a symptom highly specific to LSS.

The approach taken in developing the current LSS algorithm was distinctly different than would be used in the formation of clinical practice guidelines, which are comprehensive dossiers and offer multiple options with graded levels of evidence (7). In comparison, we provide unambiguous alternatives and clear stopping points. As such, the proposed algorithm should be considered soft guidance, appreciating that the treatment trajectory for some patients may fall outside this definitive rule set. Indeed, while we advocate for objective criteria to grade clinical and radiographic LSS severity. each clinical decision should be a shared risk/benefit discussion between physician and patient. Factors that may influence decision making include medical comorbidities and patient preference.

A primary goal in developing this algorithm was to remain both pragmatic and parsimonious with respect to the choice of diagnostic and treatment procedures. The aim was to incorporate simple choices that were immediately understandable to the practitioner. For example, we included only leg pain severity for LSS symptom severity and outcome assessment, eschewing the use of condition-specific instruments such as the Zurich Claudication Questionnaire. We felt the direct assessment of leg pain severity on a standard 11-point scale was a universally understood metric, used in daily practice with well-accepted success criteria and can be queried in a phone interview. In contrast, the Zurich Claudication Questionnaire is rarely used outside of a controlled trial setting, requires a scoring algorithm, and provides metrics over 3 separate domains have little pertinence for clinicians.

We elected not to include epidural steroid injections as a treatment option for LSS. While there remains a limited group of proponents for this intervention (52), there is a growing body of evidence that epidural steroids provide no additional benefit over local anesthetic injections in the setting of LSS (19,20,53,54). Additionally, published findings of a randomized controlled trial comparing epidural steroid injections with PILD found almost no clinical benefit associated with steroid injections in patients with LSS (55).

The flexion/extension plain film as a foundational piece of the LSS workup is noteworthy, especially for the nonspine surgeon. Interventional pain management physicians participating in a multidisciplinary team may not be accustomed to this diagnostic tool being routinely utilized in their daily practice. In our algorithm, the presence of > 3 mm of motion between flexion and extension in spondylolisthesis, indicating a hypermobile segment, triages the patient to the surgical pathway. Thus, the presence of instability is a contraindication to IPD placement. The routine use of dynamic plain film imaging and evaluation of stability has allowed the interventional pain management physician to understand biomechanics at a higher level. We believe this will ultimately allow for better and earlier identification of appropriate surgical candidates.

CONCLUSION

The operative treatment of spinal pathology in LSS

has traditionally been under the management purview of orthopedic spine surgeons and neurosurgeons. However, the recent commercial adoption of several minimally invasive LSS treatment options, such as IPD, that can be undertaken in an ambulatory surgical setting, has extended these interventions to an expanded group of physician subspecialties (6,56). Thus, we believe a team approach that integrates the knowledge base of imaging, interventional pain management, and orthopedic specialists provides the most comprehensive method for managing patients with the full array of available treatment and surgical options. This algorithm provides a straightforward clinical decision process for identifying, evaluating, and treating patients with intermittent neurogenic claudication associated with LSS.

REFERENCES

- Deer TR, Grider JS, Pope JE, et al. The MIST Guidelines: The Lumbar Spinal Stenosis Consensus Group Guidelines for minimally invasive spine treatment. Pain Pract 2018; 19:250-274.
- Weinstein JN, Tosteson TD, Lurie JD, et al. Surgical versus nonsurgical therapy for lumbar spinal stenosis. N Engl J Med 2008; 358:794-810.
- Overdevest GM, Jacobs W, Vleggeert-Lankamp C, Thome C, Gunzburg R, Peul W. Effectiveness of posterior decompression techniques compared with conventional laminectomy for lumbar stenosis. *Cochrane Database Syst Rev* 2015; 3:CD010036.
- Sengupta DK, Herkowitz HN. Lumbar spinal stenosis. Treatment strategies and indications for surgery. Orthop Clin North Am 2003; 34:281-295.
- Cushnie D, Thomas K, Jacobs WB, et al. Effect of preoperative symptom duration on outcome in lumbar spinal stenosis: A Canadian Spine Outcomes and Research Network registry study. *Spine J* 2019; 19:1470-1477.
- Hartman J, Granville M, Jacobson RE. The use of Vertiflex[®] interspinous spacer device in patients with lumbar spinal stenosis and concurrent medical comorbidities. *Cureus* 2019; 11:e5374.
- Keffer JH. Guidelines and algorithms: Perceptions of why and when they are successful and how to improve them. *Clin Chem* 2001; 47:1563-1572.
- Genevay S, Atlas SJ. Lumbar spinal stenosis. Best Pract Res Clin Rheumatol 2010; 24:253-265.
- Binder DK, Schmidt MH, Weinstein PR. Lumbar spinal stenosis. Semin Neurol 2002; 22:157-166.
- Lee SY, Kim TH, Oh JK, Lee SJ, Park MS. Lumbar stenosis: A recent update by review of literature. Asian Spine J 2015; 9:818-828.
- Lurie J, Tomkins-Lane C. Management of lumbar spinal stenosis. BMJ 2016; 352:h6234.

- Konno S, Hayashino Y, Fukuhara S, et al. Development of a clinical diagnosis support tool to identify patients with lumbar spinal stenosis. Eur Spine J 2007; 16:1951-1957.
- Tomkins-Lane C, Melloh M, Lurie J, et al. ISSLS Prize Winner: Consensus on the clinical diagnosis of lumbar spinal stenosis: Results of an international Delphi study. Spine (Phila Pa 1976) 2016; 41:1239-1246.
- Schneider MJ, Ammendolia C, Murphy DR, et al. Comparative clinical effectiveness of nonsurgical treatment methods in patients with lumbar spinal stenosis: A randomized clinical trial. JAMA Netw Open 2019; 2:e186828.
- Boonstra AM, Stewart RE, Koke AJ, et al. Cut-off points for mild, moderate, and severe pain on the Numeric Rating Scale for pain in patients with chronic musculoskeletal pain: Variability and influence of sex and catastrophizing. Front Psychol 2016; 7:1466.
- 16. Jensen MP, Tome-Pires C, de la Vega R, Galan S, Sole E, Miro J. What determines whether a pain is rated as mild, moderate, or severe? The importance of pain beliefs and pain interference. Clin J Pain 2017; 33:414-421.
- Ammendolia C, Stuber KJ, Rok E, et al. Nonoperative treatment for lumbar spinal stenosis with neurogenic claudication. Cochrane Database Syst Rev 2013; 8:CD010712.
- Minetama M, Kawakami M, Teraguchi M, et al. Supervised physical therapy vs. home exercise for patients with lumbar spinal stenosis: A randomized controlled trial. Spine J 2019; 19:1310-1318.
- Friedly JL, Comstock BA, Turner JA, et al. Long-term effects of repeated injections of local anesthetic with or without corticosteroid for lumbar spinal stenosis: A randomized trial. Arch Phys Med Rehabil 2017; 98:1499-1507.
- Perez FA, Quinet S, Jarvik JG, et al. Lumbar spinal stenosis severity by CT or MRI does not predict response to

epidural corticosteroid versus lidocaine injections. *AJNR Am J Neuroradiol* 2019; 40:908-915.

- 21. Katz JN, Harris MB. Clinical practice. Lumbar spinal stenosis. N Engl J Med 2008; 358:818-825.
- 22. Kreiner DS, Shaffer WO, Baisden JL, et al. An evidence-based clinical guideline for the diagnosis and treatment of degenerative lumbar spinal stenosis (update). Spine J 2013; 13:734-743.
- 23. de Schepper El, Overdevest GM, Suri P, et al. Diagnosis of lumbar spinal stenosis: An updated systematic review of the accuracy of diagnostic tests. *Spine* (*Phila Pa 1976*) 2013; 38:E469-481.
- 24. Schonstrom N, Willen J. Imaging lumbar spinal stenosis. *Radiol Clin North Am* 2001; 39:31-53.
- 25. Hartman J, Granville M, Jacobson RE. Radiologic evaluation of lumbar spinal stenosis: The integration of sagittal and axial views in decision making for minimally invasive surgical procedures. *Cureus* 2019; 11:e4268.
- Andreisek G, Imhof M, Wertli M, et al. A systematic review of semiquantitative and qualitative radiologic criteria for the diagnosis of lumbar spinal stenosis. AJR Am J Roentgenol 2013; 201:W735-746.
- Machado GC, Ferreira PH, Harris IA, et al. Effectiveness of surgery for lumbar spinal stenosis: A systematic review and meta-analysis. *PLoS One* 2015; 10:e0122800.
- Weinstein JN, Tosteson TD, Lurie JD, et al. Surgical versus nonoperative treatment for lumbar spinal stenosis four-year results of the Spine Patient Outcomes Research Trial. Spine (Phila Pa 1976) 2010; 35:1329-1338.
- Machado GC, Ferreira PH, Yoo RI, et al. Surgical options for lumbar spinal stenosis. Cochrane Database Syst Rev 2016; 11:CD012421.
- Zaina F, Tomkins-Lane C, Carragee E, Negrini S. Surgical versus nonsurgical treatment for lumbar spinal stenosis. Cochrane Database Syst Rev

2016:CD010264.

- 31. Held U, Steurer J, Pichierri G, et al. What is the treatment effect of surgery compared with nonoperative treatment in patients with lumbar spinal stenosis at 1-year follow-up? J Neurosurg Spine 2019; 31:1-9.
- 32. Kaye AD, Edinoff AN, Temple SN, et al. A comprehensive review of novel interventional techniques for chronic pain: Spinal stenosis and degenerative disc disease-MILD percutaneous image guided lumbar decompression, Vertiflex interspinous spacer, MinuteMan G3 interspinous-interlaminar fusion. Adv Ther 2021; 38:4628-4645.
- 33. Merkow J, Varhabhatla N, Manchikanti L, Kaye AD, Urman RD, Yong RJ. Minimally invasive lumbar decompression and interspinous process device for the management of symptomatic lumbar spinal stenosis: A literature review. Curr Pain Headache Rep 2020; 24:13.
- 34. Loguidice V, Bini W, Shabat S, Miller LE, Block JE. Rationale, design and clinical performance of the Superion®(R) interspinous spacer: A minimally invasive implant for treatment of lumbar spinal stenosis. Expert Rev Med Devices 2011; 8:419-426.
- 35. Deyo RA, Martin BI, Ching A, et al. Interspinous spacers compared with decompression or fusion for lumbar stenosis: Complications and repeat operations in the Medicare population. *Spine (Phila Pa 1976)* 2013; 38:865-872.
- Lauryssen C, Jackson RJ, Baron JM, et al. Stand-alone interspinous spacer versus decompressive laminectomy for treatment of lumbar spinal stenosis. *Expert Rev Med Devices* 2015; 12:763-769.
- Wu AM, Zhou Y, Li QL, et al. Interspinous spacer versus traditional decompressive surgery for lumbar spinal stenosis: A systematic review and meta-analysis. PLos One 2014; 9:e97142.
- Tapp SJ, Martin BI, Tosteson TD, et al. Understanding the value of minimally invasive procedures for the treatment of lumbar spinal stenosis: The case of interspinous spacer devices. Spine J 2018; 18:584-592.
- 39. Nunley PD, Patel VV, Orndorff DG,

Lavelle WF, Block JE, Geisler FH. Five-year durability of stand-alone interspinous process decompression for lumbar spinal stenosis. *Clin Interv Aging* 2017; 12:1409-1417.

- 40. Nunley PD, Deer TR, Benyamin RM, Staats PS, Block JE. Interspinous process decompression is associated with a reduction in opioid analgesia in patients with lumbar spinal stenosis. J pain Res 2018; 11:2943-2948.
- Nunley PD, Patel VV, Orndorff DG, Lavelle WF, Block JE, Geisler FH. Interspinous process decompression improves quality of life in patients with lumbar spinal stenosis. *Minim Invasive Surg* 2018; 2018:1035954.
- 42. Tekmyster G, Sayed D, Cairns KD, Raso LJ, Kim C, Block JE. Interspinous process decompression with the Superion®spacer for lumbar spinal stenosis: Real-world experience from a device registry. *Med Devices (Auckl)* 2019; 12:423-427.
- 43. Staats PS, Chafin TB, Golovac S, et al. Long-term safety and efficacy of minimally invasive lumbar decompression procedure for the treatment of lumbar spinal stenosis with neurogenic claudication: 2-year results of MiDAS ENCORE. *Reg Anesth Pain Med* 2018; 43:789-794.
- 44. Austevoll IM, Gjestad R, Grotle M, et al. Follow-up score, change score or percentage change score for determining clinical important outcome following surgery? An observational study from the Norwegian registry for Spine surgery evaluating patient reported outcome measures in lumbar spinal stenosis and lumbar degenerative spondylolisthesis. BMC Musculoskelet Disord 2019; 20:31.
- 45. Ostelo RW, Deyo RA, Stratford P, et al. Interpreting change scores for pain and functional status in low back pain: Towards international consensus regarding minimal important change. *Spine (Phila Pa 1976)* 2008; 33:90-94.
- Forsth P, Olafsson G, Carlsson T, et al. A randomized, controlled trial of fusion surgery for lumbar spinal stenosis. New Engl J Med 2016; 374:1413-1423.
- 47. Ghogawala Z, Dziura J, Butler WE,

et al. Laminectomy plus fusion versus laminectomy alone for lumbar spondylolisthesis. *New Engl J Med* 2016; 374:1424-1434.

- Thomas K, Faris P, McIntosh G, et al. Decompression alone vs. decompression plus fusion for claudication secondary to lumbar spinal stenosis. Spine J 2019; 19:1633-1639.
- Tick H, Nielsen A. Academic Consortium for Integrative Medicine & Health commentary to Health and Human Services (HHS) on inter-agency task force pain management best practices draft report. *Glob Adv Health Med* 2019; 8:2164956119857656.
- Bernstein IA, Malik Q, Carville S, Ward S. Low back pain and sciatica: Summary of NICE guidance. BMJ 2017; 356:16748.
- Markman JD, Gewandter JS, Frazer ME, et al. A randomized, doubleblind, placebo-controlled crossover trial of oxymorphone hydrochloride and propoxyphene/acetaminophen combination for the treatment of neurogenic claudication associated with lumbar spinal stenosis. Spine (Phila Pa 1976) 2015; 40:684-691.
- 52. Manchikanti L, Knezevic NN, Boswell MV, Kaye AD, Hirsch JA. Epidural injections for lumbar radiculopathy and spinal stenosis: A comparative systematic review and meta-analysis. *Pain Physician* 2016; 19:E365-E410.
- Andersson GB. Epidural glucocorticoid injections in patients with lumbar spinal stenosis. New Engl J Med 2014; 371:75-76.
- Friedly JL, Comstock BA, Turner JA, et al. A randomized trial of epidural glucocorticoid injections for spinal stenosis. New Engl J Med 2014; 371:11-21.
- 55. Benyamin RM, Staats PS; Investigators MiDASEncore. MILD® is an effective treatment for lumbar spinal stenosis with neurogenic claudication: MiDAS ENCORE randomized controlled trial. *Pain Physician* 2016; 19:229-242.
- Nunley PD, Shamie AN, Blumenthal SL, Orndorff D, Block JE, Geisler FH. Interspinous process decompression: Expanding treatment options for lumbar spinal stenosis. *Biomed Res Int* 2016; 2016:3267307.